



## The Forbidden Chest X-Ray Mimic

Mathieu Pasquier\*, Michael Cotton and Olivier Hugli

Emergency Service, University Hospital Center, Switzerland

### Clinical Image

A previously healthy 21-year-old male patient complained of a mild breathlessness and thoracic pain since many days. His vital parameters were strictly normal. The inspiratory chest film made on an ambulatory basis showed a right pneumothorax, measured at 5 cm at the hilum (Figure 1). The expiratory film was taken 37 seconds later, and shows a marked mediastinal shift, and a tracheal deviation (Figure 1). A right chest tube was inserted several hours after admission to the hospital. Standard upright inspiratory chest X-ray is the initial exam of choice when suspecting a pneumothorax [1]. In our case, inadequate indication for expiration film provided the “classical” image of a radio of tension pneumothorax which is often qualified as “forbidden”, also in this specific case this was a mimic. The diagnosis of tension pneumothorax is clinical and not radiological. When it is suspected, treatment should be instituted immediately [2].



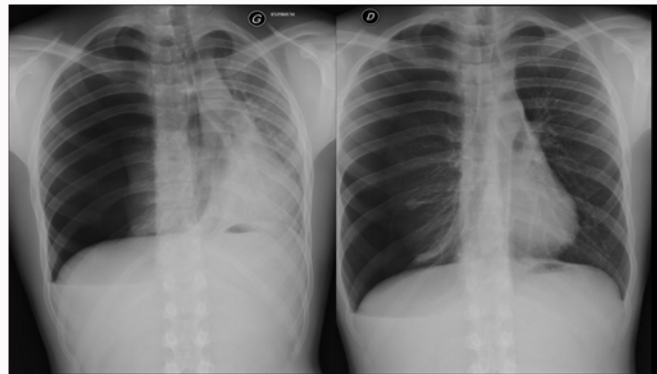

**Figure 1:** Expiratory film (left) mimicking the radiological aspect of a right tension pneumothorax. The inspiratory film (right) shows a right pneumothorax measuring 5 cm at the hilum.

### OPEN ACCESS

#### \*Correspondence:

Mathieu Pasquier, Emergency Service,  
University Hospital Center, Lausanne  
1011, Switzerland, Tel: 41795563422;  
Fax: 41213140871;

E-mail: [mathieu.pasquier@chuv.ch](mailto:mathieu.pasquier@chuv.ch)

Received Date: 09 May 2017

Accepted Date: 07 Nov 2017

Published Date: 14 Nov 2017

#### Citation:

Pasquier M, Cotton M, Hugli O. The  
Forbidden Chest X-Ray Mimic. *Ann Clin  
Radiol.* 2017; 1(1): 1004.

Copyright © 2017 Mathieu Pasquier.

This is an open access article  
distributed under the Creative  
Commons Attribution License, which  
permits unrestricted use, distribution,  
and reproduction in any medium,  
provided the original work is properly  
cited.

### References

1. Seow A, Kazerooni EA, Pernicano PG, Neary M. Comparison of upright inspiratory and expiratory chest radiographs for detecting pneumothoraces. *AJR Am J Roentgenol.* 1996;166:313-6.
2. MacDuff A, Arnold A, Harvey J; BTS Pleural Disease Guideline Group. Management of spontaneous pneumothorax: British Thoracic Society Pleural Disease Guideline 2010. *Thorax.* 2010;65(2):ii18-31.