



Case Report of Left Meningoencephalocele with CFS Leak Post-COVID-19 PCR Testing

El-Dabbas AA*

Al Bashir Hospital, Amman, Jordan

Clinical Image

A 35 years old gentleman, know case of psoriasis and gilbert syndrome

Complaining of left sided watery discharge of 2 years duration and increasing in amount after several transnasal PCR testing for COVID-19.

Two PCR tests per week for 3 months. Beta 2 transference was positive.

CT and MRI confirming left sided fovea ethmoidal is meningoencephalocele. Intra op the meningoencephalocele reaching the region of bulla ethmoidal is compressing it.

Repair done endoscopically with fat and fascia lata grafts (Figure 1).



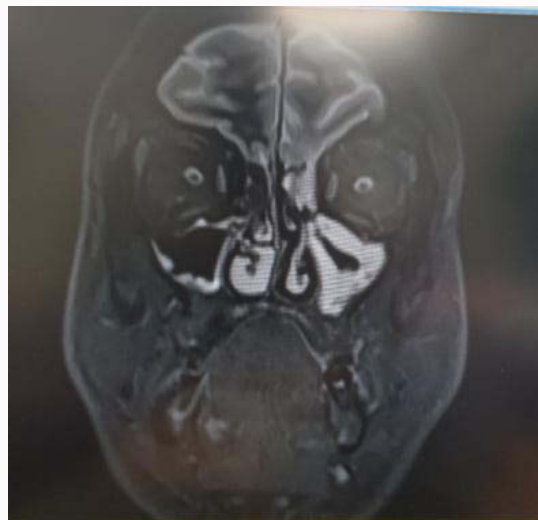

Figure 1: Repair done endoscopically with fat and fascia lata grafts.

OPEN ACCESS

*Correspondence:

Abdulmajid Atef El-Dabbas, Al Bashir Hospital, Al-Mostashfayat, Ashrafieh, Amman, Jordan, Tel: 00962798760679; Fax: +962-6-4772189;

E-mail: abooddabbas@gmail.com

Received Date: 12 Dec 2022

Accepted Date: 26 Dec 2022

Published Date: 29 Dec 2022

Citation:

El-Dabbas AA. Case Report of Left Meningoencephalocele with CFS Leak Post-COVID-19 PCR Testing. Am J Otolaryngol Head Neck Surg. 2022; 5(11): 1219.

Copyright © 2022 El-Dabbas AA. This is an open access article distributed under the Creative Commons Attribution License, which permits unrestricted use, distribution, and reproduction in any medium, provided the original work is properly cited.