

Rare Case of Limited Mouth Opening due to Sphenomandibular Ligament Calcification: Case Report and Literature Review

Alrhabi LM1,2* and Altawili ZM3

¹Department of Otolaryngology Maxillofacial Surgery, General Military Hospital, Yemen

²Department of Otolaryngology Maxillofacial Surgery, Collage of Dentistry, Queen Arwa University, Yemen

³College of Dentistry, University of Science and Technology, Yemen

Abstract

Objective: To report a case of a 7-year-old male with restricted mouth opening of sudden progression, and to discuss the diagnostic and therapeutic approach for this condition.

Materials and Methods: An initial orthopantomogram radiograph showed no signs of Temporomandibular Joint (TMJ) problems. Physiotherapy was attempted, but did not improve the case, and mouth opening construction increased by the time. Three-dimensional computed tomography scans revealed a linear radiopaque region along the sphenomandibular ligament. The patient underwent intraoperative resection of the calcified ligament by osteotome and mallet.

Results: The procedure resulted in an automatic improvement of the mouth opening.

Conclusion: The case highlights the importance of careful radiological evaluation of the oral cavity and TMJ in patients with restricted mouth opening and presents a successful therapeutic approach to the condition.

Keywords: Calcification; Limited mouth opening; Ossification; Sphenomandibular ligament; **Trismus**

OPEN ACCESS

Introduction

*Correspondence:

Zainab M Altawili, College of Dentistry, University of Science and Technology, Sana'a, Yemen, Tel: 00967775900434; E-mail: dentzee7@mail.com/ zmaltawili23@gmail.com

> Received Date: 20 Feb 2023 Accepted Date: 09 Mar 2023 Published Date: 16 Mar 2023

Citation:

Alrhabi LM, Altawili ZM. Rare Case of Limited Mouth Opening due to Sphenomandibular Ligament Calcification: Case Report and Literature Review. Am J Otolaryngol Head Neck Surg. 2023; 6(2): 1228.

Copyright © 2023 Alrhabi LM. This is an open access article distributed under the Creative Commons Attribution License, which permits unrestricted use, distribution, and reproduction in any medium, provided the original work is properly cited.

The Sphenomandibular ligament is a band of connective tissue that runs from the spine of the sphenoid bone to the lingula of the mandible [1]. Its function is to provide stability and support to the Temporomandibular Joint (TMJ) by limiting excessive movement of the mandible.

During jaw movement, the sphenomandibular ligaments work in conjunction with other ligaments and muscles to control the motion of the mandible. Specifically, it helps to prevent the mandible from moving too far forward or backward, which could lead to dislocation or damage to the joint. Additionally, it helps to maintain the alignment of the mandible with skull, ensuring that the teeth of the upper and lower jaw remain in proper occlusion [2].

While the sphenomandibular ligament is not the only structure that contributes to TMJ stability, it plays an important role in maintaining proper joint function. Dysfunction or damage to sphenomandibular ligament can lead to a variety of TMJ disorders, such as trismus [3].

Trismus which the mouth is unable to open fully. It effects on the patient's quality of life as well as complicate the medical procedures [4,5]. Trismus can make intubation more challenging [5]. Treatment of mouth locking depends on underlying cause, and can include physiotherapy, medication, and surgical intervention [6-8]. Early diagnosis and prompt treatment of trismus can help improve outcomes and minimize the impact on the patient's quality of life.

Case Presentation

A 7-year-old male presented to the maxillofacial department, General Military Hospital, Sana'a, Yemen with his parents who complained from progressive constriction of their child's mouth opening lasted for three years. The boy was not complained from pain. Parents reported gradual limitation of their child's mouth opening since he was four-year-old, and not mentioned any facial trauma. Parents declared admission to private dental clinic, where advised to conservatively mange

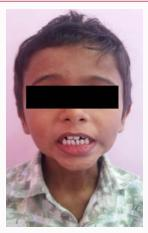

Figure 1: Patient unable to open the mouth.

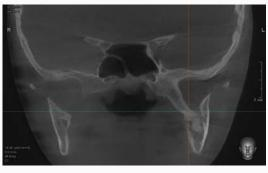

Figure 2: Coronal view of CT showing ossification of left sphenomandibular ligament.

with physiotherapy including use of wooden tongue depressor blade to increase opening by 1 mm. 'This treatment was not helpful to maximize mouth opening' as they mentioned. However, parents stated that by doing physical therapy the child complained from pain; therefore, they decided to terminate the treatment and after that the restriction was in progression.

After three-year of problem progression, child and his parents admitted to the local Maxillofacial Department of General Military Hospital, Sana'a, and Yemen. In clinical examination, edge-to-edge occlusion an inter-incisal distance of 1 mm (Figure 1), left lateral extrusion of 0 mm, and right lateral extrusion of 0 mm. Previous TMJ symptoms or relevant medical history were denied from patient's parents. A further referral to Maxillofacial Radiology Center for three-dimensional Computed Tomography (CT) scans revealed radiopacity of left Sphenomandibular ligament (Figure 2). This was managed by surgical intervention.

A diagnostic radiograph of three-dimensional Computed Tomography (CT) scan (Figure 2, 3) was initially reported to show linear radio-opaque within the left sphenomandibular ligament. General anesthesia accomplished using blind nasal intubation (Figure 4). A left triangular mucosal incision at molar area was planned through an intraoral approach. Elevation of mucoperiosteal flap using molt #9 periosteal elevator and detection of calcified ligament. By using osteotome and mallet, the calcified ligament dissected at the lingula. Immediately, the mouth opened with help of mouth gag (Figure 5). Dissected ossified ligament is shown in Figure 6. Flap closed by using 3.0 Vicryl interrupted sutures.

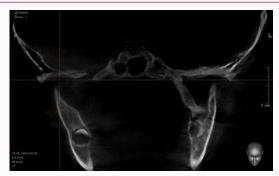

Figure 3: Coronal view of CT showing calcification extend through the whole body of left sphenomandibular ligament.

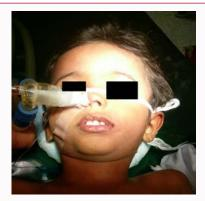

Figure 4: General anesthesia accomplished using blind nasal intubation through.

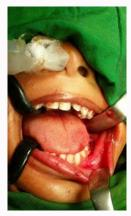

Figure 5: Immediate opening occur after calcified ligament excision.

Parents instructed to keep their child under nothing be oral (NPO) until full anesthesia recovery. Then resume soft diet. For maintaining good oral hygiene, mouth washes and teeth brushing started day two after operation. Antibiotics and analgesics (Augmentin 312 mg syrup 10cc, Ibuprofen 200 syrup 10cc, and Dexamethasone 4 mg) were prescribed. Patient discharged on third day after operation.

The histopathological test confirmed that the radio-opacity was represent calcification affecting the majority of the Sphenomandibular ligament.

Discussion

Trismus a restricted mouth opening is rarely seen with children [9]. It can be caused by congenital or acquired disorders. Congenital

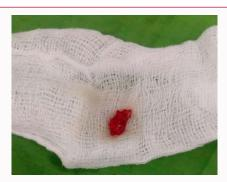

Figure 6: The excised part of calcified ligament.

causes include various syndromes and diseases, while acquired causes can be due to infection, iatrogenic, trauma, or oral care [10]. Trismus can present a challenge for intubation and have serious implications for feeding and breathing, particularly in newborns.

A very rare situation reported, trismus due to skull ligament ossification [11]. Sphenomandibular ligament ossification is a very rare cause of trismus, and its pathogenesis is not well understood. Sphenomandibular ligament is a thin, flat, fibrous band that limits the inferior movement of the mandible during mouth opening [12]. Sphenomandibular calcification is very rare, only one case reported in past 20 years combined by mastication muscle ossification [13]. Its detection through two-dimensional radiographs is difficult due to bony superimposition. CT or MRI scans are more effective at revealing soft tissue calcification [14].

Myositis ossificans is an uncommon disease characterized by the formation of mature bone on muscles or related soft tissues [15]. There are two forms of myositis ossificans: Munchmeyer's disease and # (MOT) [16-18]. Munchmeyer's disease may occur after trauma or develop in infancy as an autosomal dominant disease. MOT is localized and attributed to violent or repeated trauma. The pathogenesis of myositis ossificans is poorly understood, but metaplasia of connective tissue cells due to exposure of bone morphogenic proteins is a widely accepted theory [19].

In present case, diagnostic CT scans show faint linear calcification along the sphenomandibular ligament confirmed by the clinical finding of a dissected bony-like tissue then confirmed by histopathologic report. The initial confusion of the MRI and CT reports can be explained by the ligament's proximity to the lateral pterygoid and temporalis muscles, and that this condition is unfamiliar to surgeons and radiologists alike.

When patients with limited mouth opening undergo oral and maxillofacial surgery, several methods can be used for general anesthesia, including blind nasal intubation, retrograde intubation, and McCoy Laryngoscope [20-23]. In present case, general anesthesia was achieved through blind nasal intubation (Figure 5).

Surgical intervention is necessary for ossification of soft tissue ligaments. In the present case, physiotherapy did not improve the patient's condition, and gradual constriction progressed. Excision of the calcified ligament immediately resolved the problem.

Acknowledgement

The authors would like to express their gratitude to all the doctors and assistants whose valuable participation during the surgery contributed to the smooth execution of the procedure.

References

- Burch JG. The cranial attachment of the sphenomandibular (tympanomandibular) ligament. Anat Rec. 1966;156(4):433-7.
- Abe S, Ouchi Y, Ide Y, Yonezu H. Perspectives on the role of the lateral pterygoid muscle and the sphenomandibular ligament in temporomandibular joint function. CRANIO. 1997;15(3):203-7.
- 3. Keith DA, Siegel NS, Moreno-Hay I. Is there an association between otologic symptoms and temporomandibular disorders? An evidence-based review. J Am Dent Assoc. 2022;153(11):1096-103.
- 4. Gondivkar SM, Gadbail AR, Sarode SC, Dasgupta S, Sharma B, Hedaoo A, et al. Prevalence of trismus and its impact on oral health-related quality of life in patients treated for oral squamous cell carcinoma. Asian Pac J Cancer Prev. 2021;22(8):2437-44.
- Li L, London Jr NR, Prevedello DM, Carrau RL. Anatomy of the sphenoidal spine and its implications in endoscopic endonasal surgery of the infratemporal fossa. Head Neck. 2022;44(4):835-43.
- 6. Rasotra R. Effectiveness of physiotherapy Intervention on trismus (lock-jaw): A case report. Int J Health Sci. 2022;6:912-20.
- Shibl M, Ali K, Burns L. Effectiveness of pre-operative oral corticosteroids in reducing pain, trismus and oedema following lower third molar extractions: A systematic review. Br Dent J. 2021:1-8.
- 8. Smeets M, Croonenborghs T-M, Van Dessel J, Politis C, Jacobs R, Bila M. The effectiveness of surgical methods for trismus release at least 6 months after head and neck cancer treatment: Systematic review. Front Oral Health. 2022;2:810288.
- 9. Shires PM, Chow G. Trismus in the paediatric population. Dev Med Child Neurol. 2015;57(4):339-43.
- Geraldo V, Assaf A, Assaf M, Assaf S, Chauhan A, Ibrahim R. Case report: Congenital absence of uvula and trismus-a rare presentation of Van der Woude syndrome. F1000Res. 2020;9(166):166.
- 11. Aggarwal B, Gupta M, Kumar H. Ossified ligaments of the skull. J Anat Soc India. 2012;61(1):37-40.
- 12. Gray H, Standring S. Gray's anatomy: The anatomical basis of clinical practice: Churchill Livingstone; 2008.
- 13. Salha R, Shah J, Sidebottom A. Sphenomandibular ligament calcification causing progressive restriction of mouth opening: Case report and literature review. Oral Surg. 2014;7(3):184-6.
- Saka B, Stropahl G, Gundlach K. Traumatic myositis ossificans (ossifying pseudotumor) of temporal muscle. Int J Oral Maxillofac Surg. 2002;31(1):110-1.
- 15. Li C, Yang C, Qiu W, Qiu Y, Jiang Q, Chen M. Myositis ossificans of the masticatory muscle monitored over three generations: A case report and review of the literature. Exp Ther Med. 2020;19(4):2622-6.
- Igrutinovic G, Mladenovic J, Jakovljevic A, Dimic S, Elek Z, Milosavljevic S. Non-traumatic myositis ossificans of the thigh: A case report. Ann Ital Chir. 2019.
- 17. Garcia Callejo FJ, Morant Ventura A, Orts Alborch MH, Blay Galaud L, Marco Algarra J. [Head and neck lesions caused by systemic progressive ossifying fibrodysplasia (Munchmeyer's disease]. Acta Otorrinolaringol Esp. 2000;51(7):646-54.
- 18. Sferopoulos NK, Kotakidou R, Petropoulos AS. Myositis ossificans in children: A review. Eur J Orthop Surg Traumatol. 2017;27(4):491-502.
- Kubota T, Yamamoto T, Ichioka H, Yamamoto K, Kanamura N, Kamegai A, et al. Biological implications of fetuin for bone remodeling system and possible evidence for its use in heterotopic ossification. J Oral Maxillofac Surg Med Pathol. 2012;24(1):36-41.
- 20. Dubey PK, Dubey P, Kumar N, Bhardwaj G, Kumar N. Blind nasal

- intubation revisited: No longer a blind technique? J Emerg Med. 2017;52(2):231-4.
- 21. Vadepally AK, Sinha R, Kumar A. Retrograde intubation through nasal route in patients with limited mouth opening undergoing oral and maxillofacial surgery. J Oral Biol Craniofac Res. 2018;8(1):30-34.
- 22. Reena, Rastogi V. Limited mouth opening: Retrograde intubation revisited. Saudi J Anaesth. 2018;12(2):349-51.
- 23. Bansal T, Taxak S, Yadav A, Singh S. McCoy laryngoscope: A savior in patient with limited mouth opening. J Anaesthesiol Clin Pharmacol. 2019;35(3):406-07.