



Pylephlebitis-An Uncommon Complication of Diverticulitis

Nivedita Sudhekar^{1*} and Amit P Desai²

¹Department of Internal Medicine, Texas Health Presbyterian Hospital, USA

²Department of Gastroenterology, Texas Health Presbyterian Hospital, USA

Keywords

Pylephlebitis; Diverticulitis; Computed tomographic scan

Clinical Image

A 64 year old male was admitted to the intensive care unit with *Escherichia coli* sepsis. His Magnetic Resonance Cholangiopancreatography (MRCP), followed by a Computed Tomographic scan (CT), revealed a non-occlusive thrombus of splenic vein with extension into the superior mesenteric vein and a peri-colonic abscess associated with sigmoid diverticulitis (Figure 1). He was managed with appropriate antibiotics without anticoagulation. As his clinical status deteriorated, CT scan was repeated. It revealed perforation of the abscess and pylephlebitis (Figure 2) [1]. He underwent an emergent Hartmann's procedure. Pylephlebitis, a suppurative thrombosis of the portal venous system, is a rare complication associated with intra-abdominal infections especially appendicitis and diverticulitis [2]. Etiology is polymicrobial, with *Escherichia coli* and *Bacteroides* species being the common pathogens. Treatment is source control and tailored antibiotic therapy. Anticoagulation use remains controversial. There is a high rate of mortality even with early management [3].

OPEN ACCESS

*Correspondence:

Nivedita Sudhekar, Department of Internal Medicine, Texas Health Presbyterian Hospital, 8200 Walnut Hill Ln, Dallas, Texas, USA, E-mail: niveditapriya@gmail.com

Received Date: 17 Apr 2018

Accepted Date: 27 Apr 2018

Published Date: 02 May 2018

Citation:

Sudhekar N, Desai AP. Pylephlebitis- An Uncommon Complication of Diverticulitis. J Gastroenterol Hepatol Endosc. 2018; 3(2): 1041.

Copyright © 2018 Nivedita Sudhekar. This is an open access article distributed under the Creative Commons Attribution License, which permits unrestricted use, distribution, and reproduction in any medium, provided the original work is properly cited.

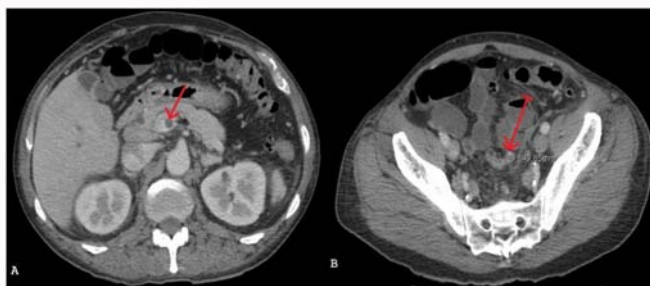

Figure 1: (A) Splenic vein thrombus (arrow) and (B) Pericolic abscess with sigmoid diverticulitis (arrow).

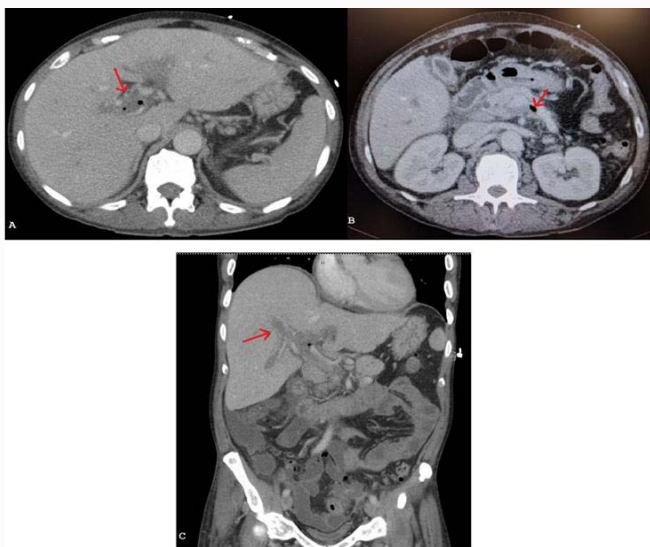

Figure 2: Air in the portal system (A) Portal vein, (B) Splenic vein, (C) Portal confluence thrombus.

References

1. Choudhry AJ, Baghdadi YM, Amr MA, Alzghari MJ, Jenkins DH, Zielinski MD. Pylephlebitis: A review of 95 cases. *J Gastrointest Surg.* 2016;20(3):656-61.
2. Plemmons RM, Dooley DP, Longfield RN. Septic thrombophlebitis of the portal vein (pylephlebitis): Diagnosis and management in the modern era. *Clin Infect Dis.* 1995;21(5):1114-20.
3. Baril N, Wren S, Radin R, Ralls P, Stain S. The role of anticoagulation in pylephlebitis. *Am J Surg.* 1996;172(5):449-52.